PALLE SANJEEVAREDDY 08/12/2020 11:16:32

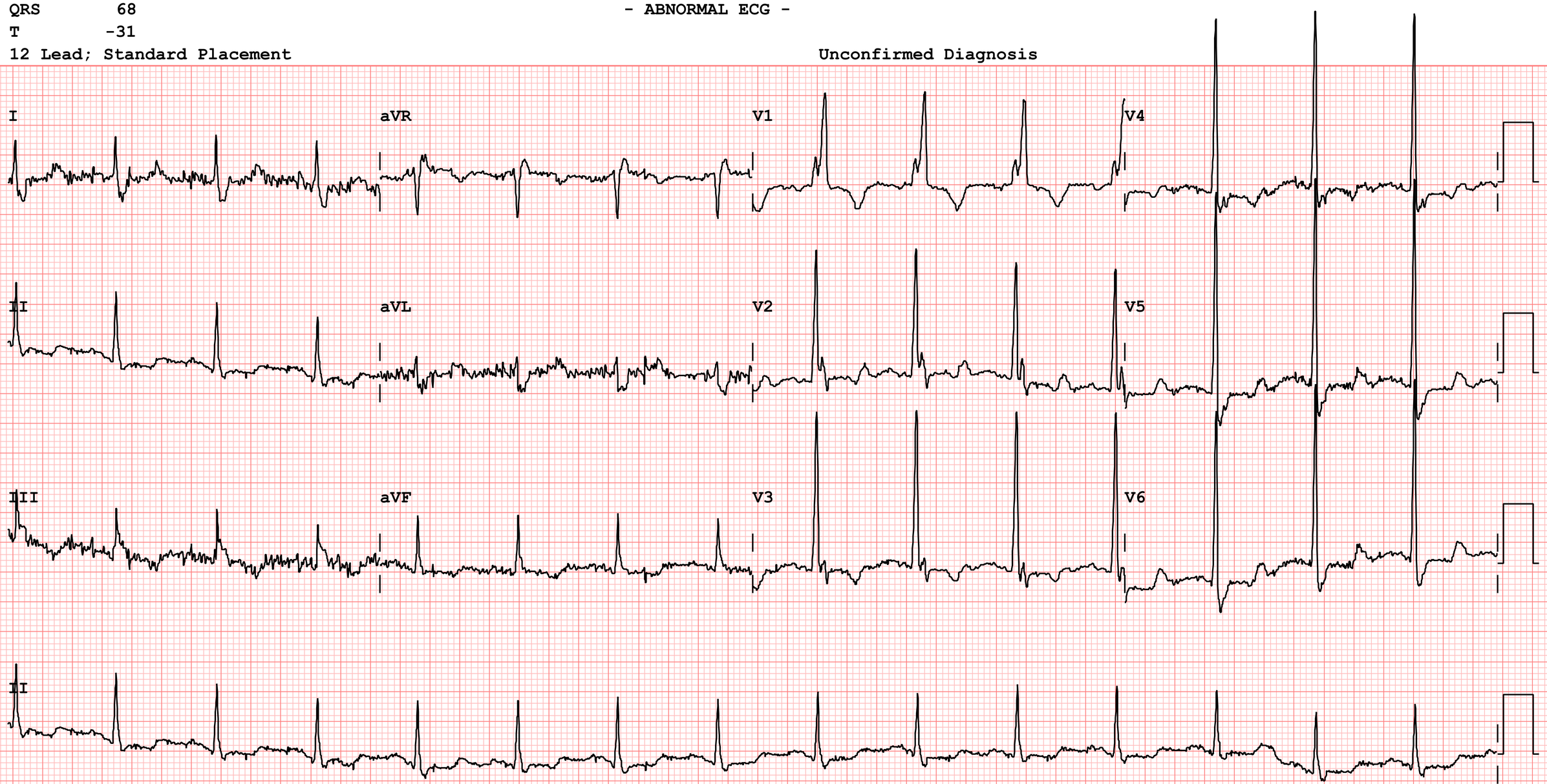
90 Years Male SRINIVASA HEART CENTRE,HNK,WGL.

Rate	89	. SINUS RHYTHM.....normal P axis, V-rate 50- 99
RR	674	. RIGHT BUNDLE BRANCH BLOCK.....QRSd>120, terminal axis(90,270)
PR	153	. CONSIDER LEFT VENTRICULAR HYPERTROPHY.....(S V1/V2+R V5/V6) >3.50mV
QRSD	133	. PROBABLE INFERIOR INFARCT, AGE INDETERMINATE.....Q>35mS, T neg, II III aVF
QT	418	. PROLONGED QT INTERVAL.....QTc >500mS
QTcB	509	. ARTIFACT IN LEAD(S) I,II,III,aVR,aVL,aVF,V2,V3,V4,V5,V6 AND BASELINE WANDER IN LE
QTcF	477	AD(S) III,V5
--AXIS--		
P	36	
QRS	68	
T	-31	

- ABNORMAL ECG -

12 Lead; Standard Placement

Unconfirmed Diagnosis



Device: Speed: 25 mm/sec Limb: 10 mm/mV Chest: 10.0 mm/mV F 60~ 0.15-150 Hz 100B CL P?